

**PennHIP Report**

Referring Veterinarian: Dr Mandy Hall	Clinic Name: Stone Ridge Veterinary Medical Center of Conroe
Email: info@conroevets.com	Clinic Address: 2555 S. Loop 336 West Conroe, TX 77304
	Phone: (936) 521-1789
	Fax: (936) 521-1634

**Patient Information**

Client: Lund, Sheena	Tattoo Num:
Patient Name: 7-L's Lonesome Claire	Patient ID: 161935
Reg. Name: 7-L's Lonesome Claire	Registration Num: SS20609301
PennHIP Num: 163902	Microchip Num: 982091062676723
Species: Canine	Breed: GOLDEN RETRIEVER
Date of Birth: 14 Jul 2020	Age: 15 months
Sex: Female	Weight: 50.5 lbs/22.9 kgs
Date of Study: 22 Oct 2021	Date Submitted: 22 Oct 2021
Date of Report: 28 Oct 2021	

**Findings**

Distraction Index (DI): Right DI = 0.54, Left DI = 0.60.  
 Osteoarthritis (OA): **No radiographic evidence of OA for either hip.**  
 Cavitation/Other Findings: No cavitation present.

**Interpretation**

Distraction Index (DI): The laxity ranking is based on the hip with the greater laxity (larger DI). In this case the DI used is 0.60.  
 OA Risk Category: The DI is between 0.50 and 0.69. This patient is at moderate risk for hip OA.  
 Distraction Index Chart:



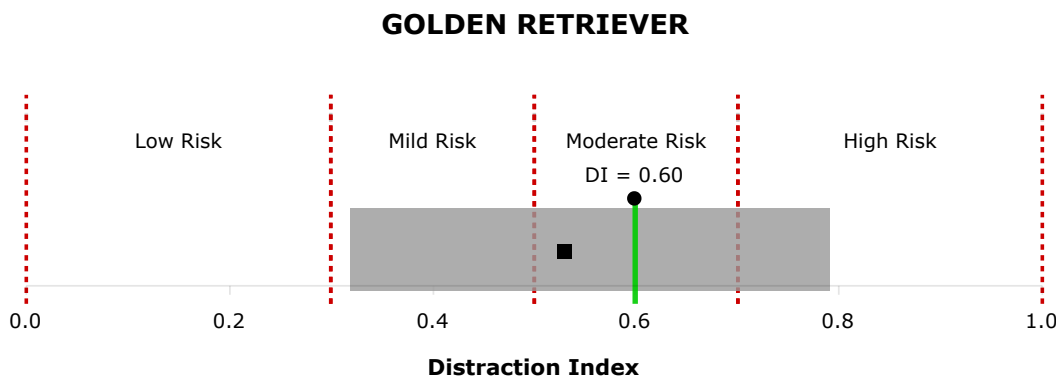

**BREED STATISTICS:** This interpretation is based on a cross-section of 22965 canine patients of the GOLDEN RETRIEVER breed in the AIS PennHIP database. The gray strip represents the central 90% range of DIs (0.32 - 0.79) for the breed. The breed average DI is 0.53 (solid square). The patient DI is the solid circle (0.60).

**SUMMARY:** The degree of laxity (DI = 0.60) falls within the central 90% range of DIs for the breed. This amount of hip laxity places the hip at a moderate risk to develop hip OA. **No radiographic evidence of OA for either hip.**